

PRACTICAL PATHOLOGY FOR PHARMACY STUDENTS

Section 5

SENILE (BENIGN) PROSTATIC HYPERPLASIA



Lipoma

Whitish foci
of calcification

yellow colour of
the cut surface



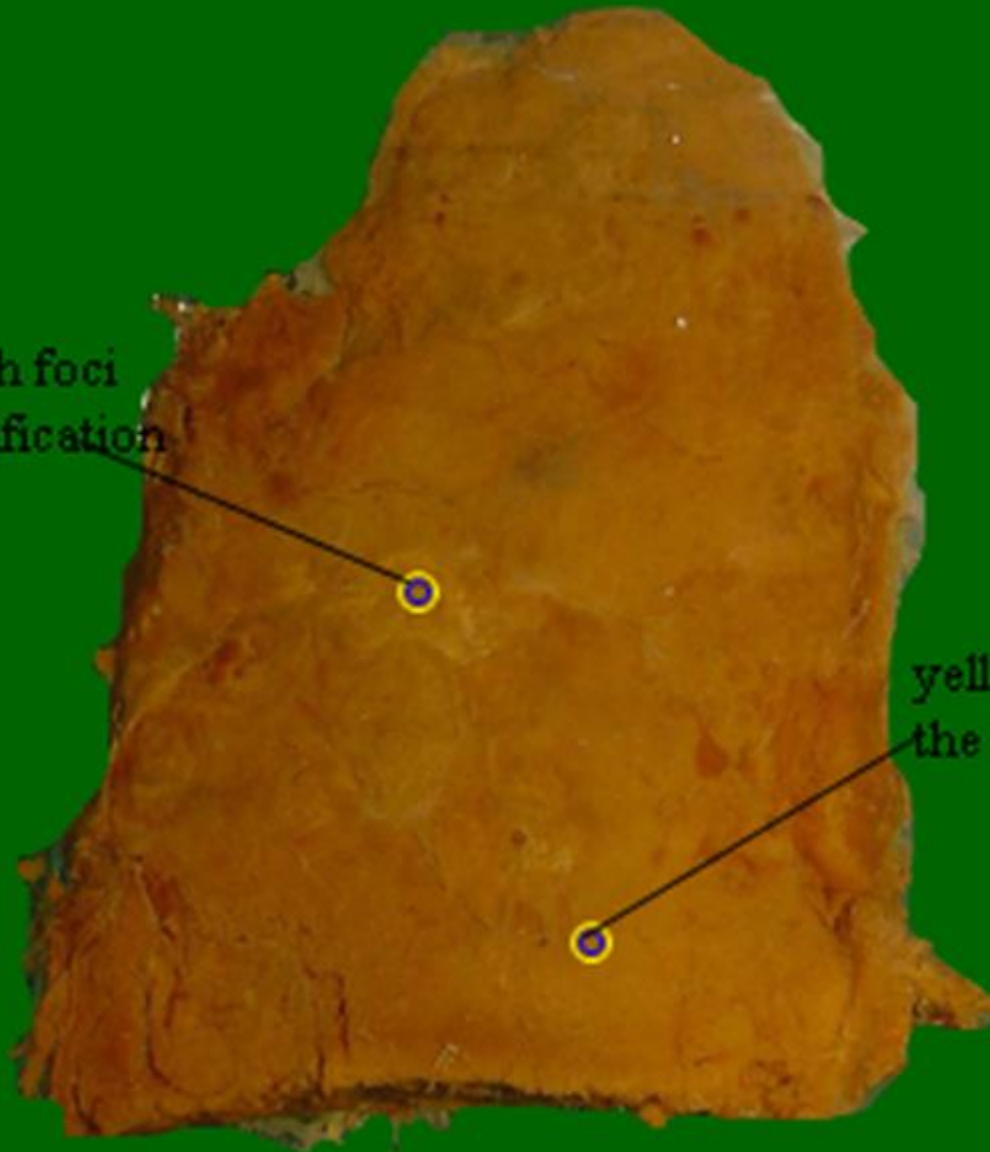

Submucous Leiomyoma (Fibromyoma = Fibroid).



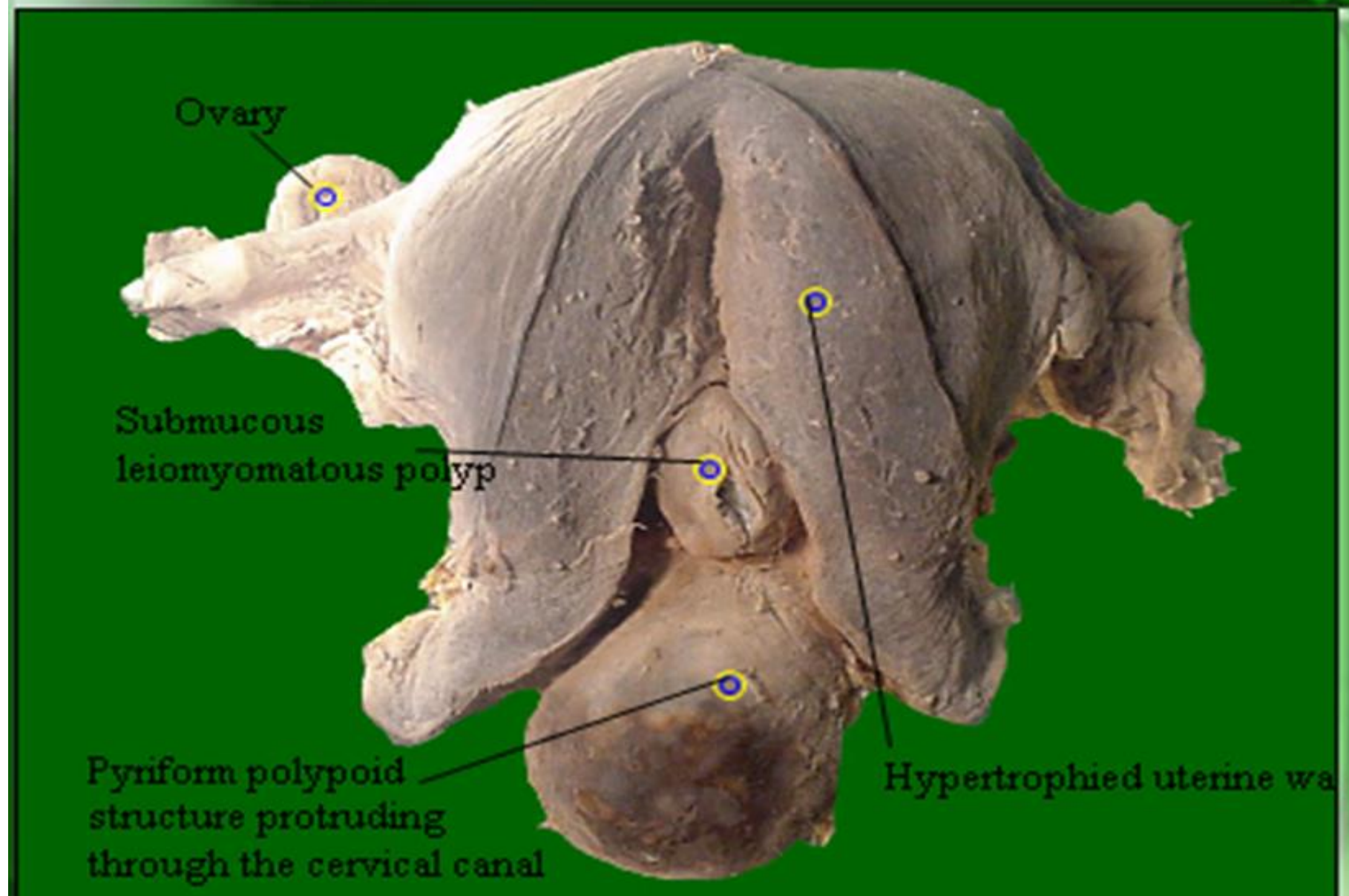

Subserous Leiomyoma (Fibromyoma = Fibroid)



Polypoid Carcinoma of Urinary Bladder, Senile Hyperplasia of Prostate

Polypoid mass grayish
white in color
with rough surface

Interior of
the bladder

Enlarged nodular
prostate



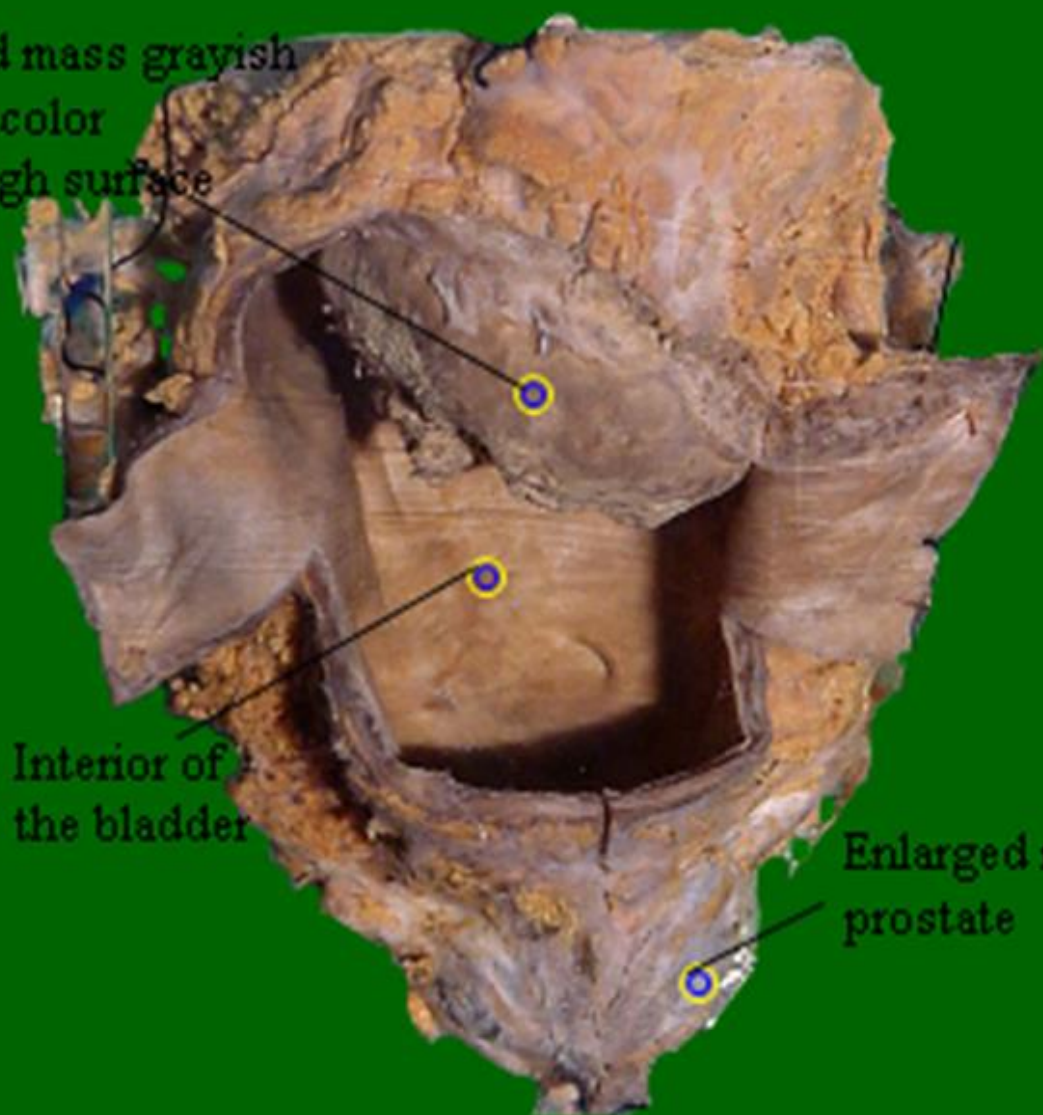

Diffuse Infiltrating Carcinoma of Urinary Bladder, Hydroureter, Benign Prostatic Hyperplasia

Diffuse infiltrating tumor causing thickening of the wall with nearly obliterated bladder lumen



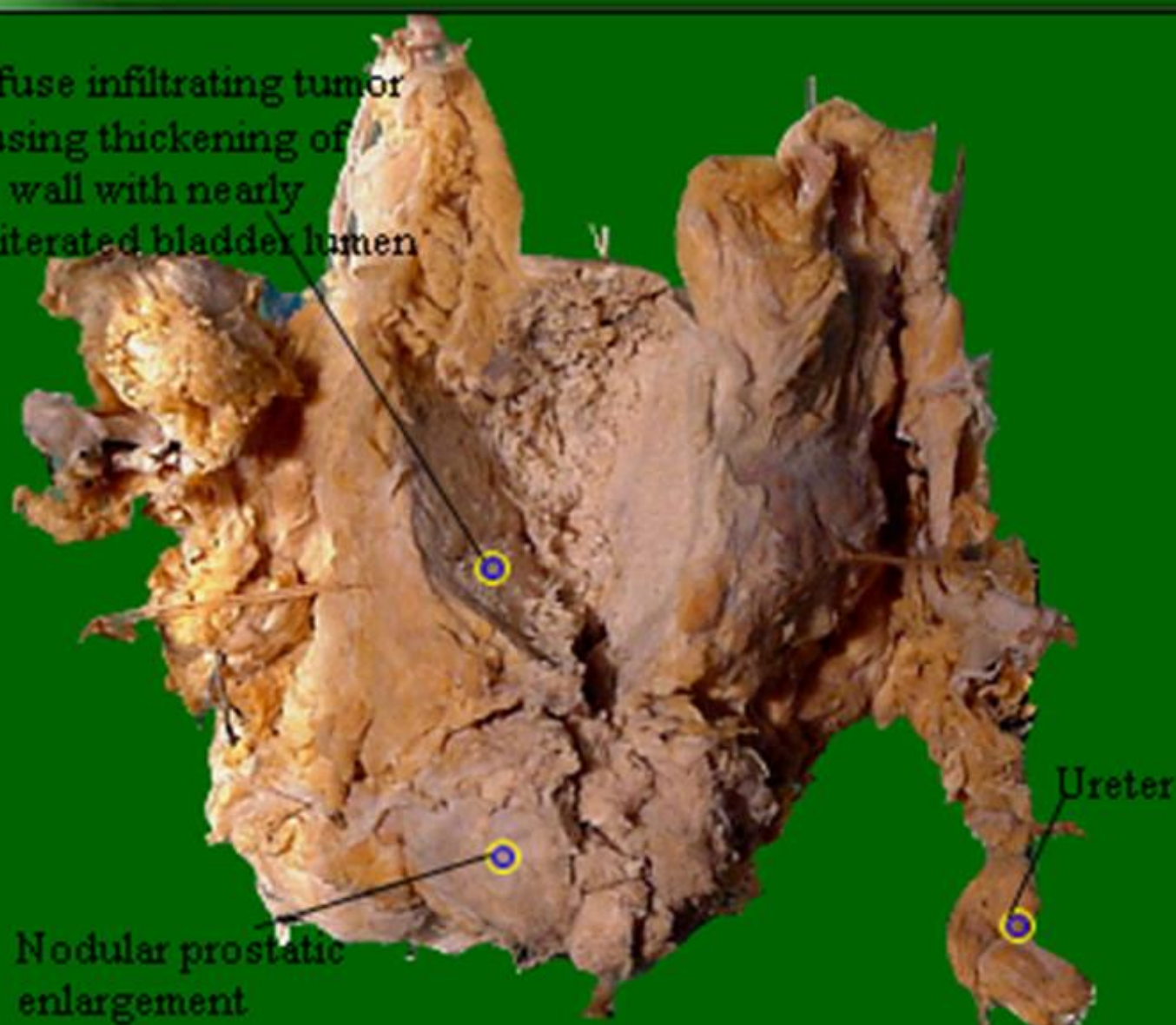

Ureter

Nodular prostatic enlargement

Carcinomatous Ulcers of Large Intestine

Malignant Ulcer of the Skin

Necrotic floor

Malignant ulcer w/
raised everted edge

Site of incision
for the biopsy



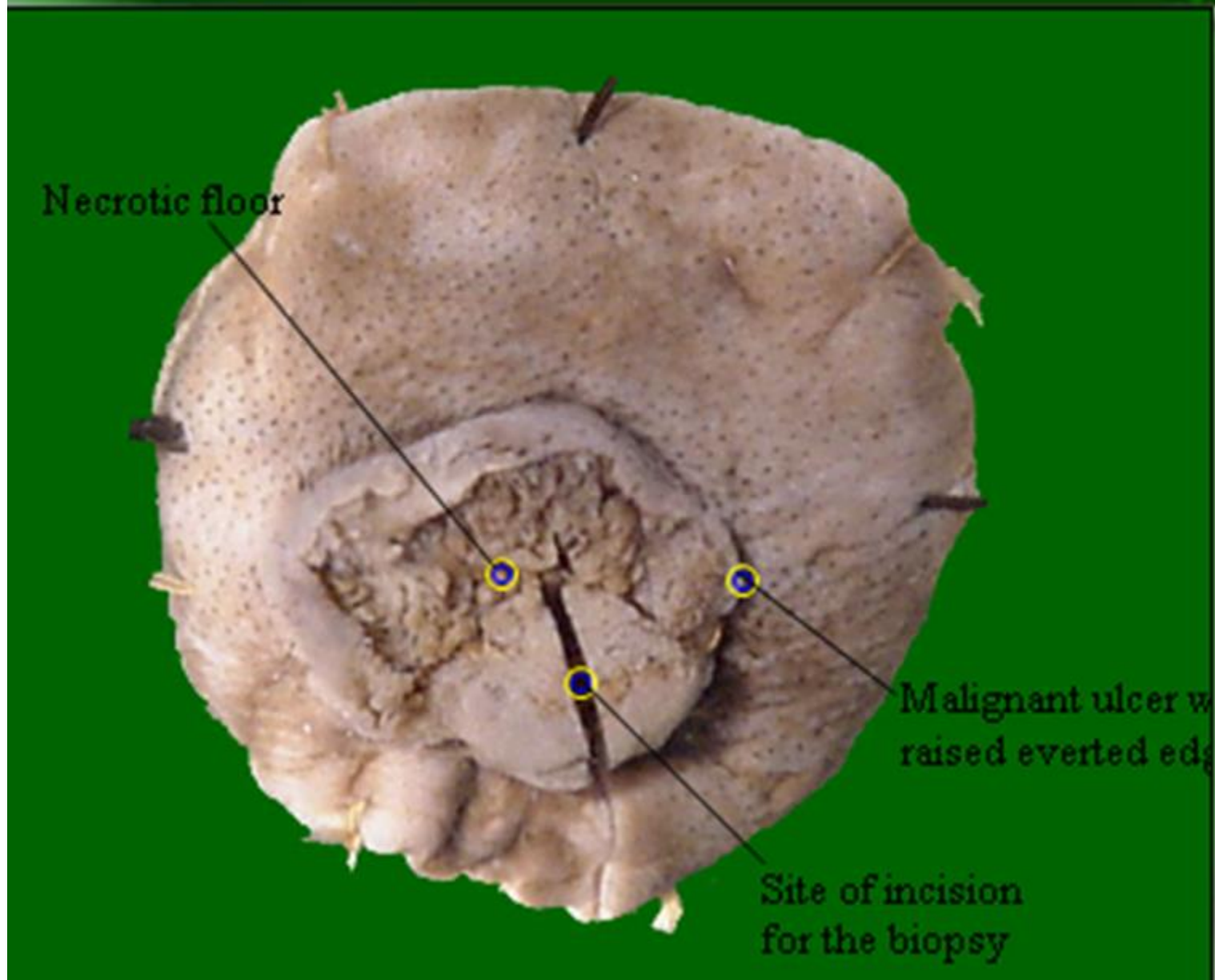

Melanoma (Malignant) of the Palm (Nodular Type)

Irregular hard tumor
mass with brown to black
colour and ulceration
of the overlying skin

